Sevinç BAYRAK, MD; Ekrem Said KANKILIÇ, MD; Ali Osman KÖKSAL, MD; Mehtap ACAR, MD; Ayşe TÜRKMEN, MD; Selen GÜLER, MD Role of Short-Term Oral Corticosteroid in Pediatric Sleep Disordered Breathing and Adenoid Hypertrophy on Treatment Outcome

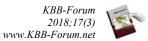

CLINICAL STUDY

ROLE OF SHORT-TERM ORAL CORTICOSTEROID IN PEDIATRIC SLEEP DISORDERED BREATHING AND ADENOID HYPERTROPHY ON TREATMENT OUTCOME

Sevinç BAYRAK¹, MD; Ekrem Said KANKILIÇ¹, MD; Ali Osman KÖKSAL², MD; Mehtap $ACAR^{3}$, MD; Ayşe TÜRKMEN², MD; Selen GÜLER², MD

¹Keçiören Eğitim ve Araştrıma Hastanesi, Kulak Burun Boğaz Baş ve Boyun Cerrahisi, Ankara, Turkey ²Keçiören Eğitim ve Araştırma Hastanesi, Pediatri Kliniği, Ankara, Turkey ³Dr. Sami Ulus Çocuk Hastalıkları Eğitim ve Araştırma Hastanesi, Pediatri Kliniği, Ankara, Turkey

SUMMARY

Introduction and objectives: Adenoid hypertrophy and sleep disordered breathing (SDB) are generally considered common diseases of childhood. Oral corticosteroids have been used to treat upper airway blockages through their anti-inflammatory and lympholytic impacts. Although nasal corticosteroids are widely used in adenoid hypertrophy, there are few information about the effects of oral corticosteroids to the adenoid tissue. We supposed that oral corticosteroid treatment may be helpful in adenoid hypertrophy due to its inflammatory related background. According to this idea we evaluated the effect of short-term oral corticosteroid treatment on adenoid hypertrophy in patients receiving oral corticosteroids for any other reasons.

Methods: A prospective, observational study was conducted. In total, 51 children (2–11years old) were enrolled into this study. All patients received a 3-day course of oral corticosteroid (1 mg/kg) treatment. They were evaluated before treatment and immediately after treatment with the obstructive sleep apnea (OSA)-18 quality of life survey and a transnasal endoscopic examination. In addition, the evaluation of each patient included history, physical examination, and blood tests. We compared the OSA-18 survey score and adenoid size between before and after treatment.

Results: The total OSA-18 score and adenoid size reduced significantly after treatment (P < 0.001). There was no complication after treatment with an oral corticosteroid.

Conclusion: We observed reduction in adenoid size and symptomatic healing of SDB according to the OSA-18 score with 3-day course of oral corticosteroid. Without knowing the long term efficiency and systemic effect results of 3-day oral corticosteroid, it shouldn't be used as a routine treatment for adenoid hypertrophy and SDB.

Keywords: Corticosteroid, Oral treatment, Sleep disorder, Adenoid

KISA DÖNEM ORAL KORTİKOSTEROİD KULLANIMININ PEDİATRİK UYKU BOZUKLUĞU VE ADENOİD HIPERTROFISINE ETKİSİ ÖZET

Giriş ve amaç: Adenoid hipertrofisi ve uyku bozukluğu olan solunum çocukluk çağının sık karşılaşılan hastalıklarındandır. Oral kortikosteroidler antiinflamatuar ve lenfolitik etkileri sayesinde üst havayolu obstrüksiyonuna yol açan hastalıklarda kullanılmaktadır. Adenoid hipertrofi tedavisinde nazal kortikosteroidler yaygın kullanılmasına rağmen oral kortikosteroidlerin adenoid dokusu üzerine olan etkileri hakkında çok az bilgi bulunmaktadır. Adenoid hipertrofisinin inflamatuar zeminle ilişkisine bağlı olarak oral kortikosteroid tedavisinin adenoid hipertrofi tedavisinde faydalı olabileceği düşüncesi ile herhangi bir nedenle oral kortikosteroid alan hastaların adenoid dokusu üzerine olan etkilerini araştırdık.

Metod: Prospektif gözlemsel çalışma planlandı. Toplam 51 hasta (2 ile 11 yaş arasında) çalışmaya dahil edildi. Her hastaya (1 mg/kg) 3 günlük oral kortikosteroid tedavisi verildi. Tedavi öncesinde ve sonrasında hastaların ailelerine obstrüktif uyku apnesi anketi (OSA-18) değerlendirmesi ve hastalara transnazal endoskopik değerlendirme yapıldı. Ayrıca her hastanın anamnezi, fizik muayenesi ve kan testleri değerlendirildi. Tedavi öncesi ve sonrasında OSA-18 anket sonuçları ve adenoid büyüklüğü karşılaştırmaları yapıldı.

Sonuç: OSA-18 skorunda ve adenoid büyüklüklerinde tedavi sonrasında anlamlı azalma görüldü (p<0,001). Tedavi sonrasında herhangi bir komplikasyon görülmedi.

Sonuç: Yaptığımız çalışmada kısa dönem oral kortikosteroid tedavisi sonrasında adenoid büyüklüğünde küçülme ve OSA-18 skorlarında düzelme gördük. Ancak 3 günlük oral kortikosteroid kullanımının uzun dönem tedavi etkinlik sonuçları ve geç dönem sistemik etkileri bilinmeden rutin tedavi olarak kullanılmaması gerektiğini düşünüyoruz.

Anahtar Sözcükler: Kortikosteroid, Oral tedavi, Uyku bozukluğu, Adenoid

Corresponding Author: Sevinç Bayrak MD Keçiören Eğitim ve Araştrıma Hastanesi, Kulak Burun Boğaz Baş ve Boyun Cerrahisi, Ankara, Türkiye, E-mail: adigesevinc@hotmail.com

Received: 19 July 2018, revised for: 26 July 2018, accepted for publication: 27 July 2018

INTRODUCTION

The pharyngeal tonsil (adenoid) is a mass of lymphoid tissue in our body located above the tonsils in the roof of the nasopharynx. This lymphoid tissue is inclined to substantial hypertrophy under adverse Sevinç BAYRAK, MD; Ekrem Said KANKILIÇ, MD; Ali Osman KÖKSAL, MD; Mehtap ACAR, MD; Ayşe TÜRKMEN,
MD; Selen GÜLER, MD
Role of Short-Term Oral Corticosteroid in Pediatric Sleep Disordered Breathing and Adenoid Hypertrophy on Treatment
OutcomeKBB-Forum
2018;17(3)
www.KBB-Forum.net

conditions, such as chronic and recurrent infections of the upper respiratory tract or allergies (or both).^{1,2} Adenoidal hypertrophy is generally regarded a common status of childhood and presents one of the most common indications for surgery in children.³

A hypertrophic adenoid can block the nasal airway passage and give cause for symptoms, physical signs, and diseases (mouth breathing, hyponasal voice and nocturnal snoring, growth deficiency, cor pulmonale, otitis media with effusion, obstructive sleep apnea, eustachian tube dysfunction, chronic adenoidal infection, etc.).^{4,5}

Methods for diagnosis of adenoid hypertrophy comprise a clinical history, examination (e.g. with a transoral mirror), imaging (e.g. lateral nasopharyngeal x-ray)⁶, or by direct palpation, usually with the patient under general anesthesia at the time of another surgery. The gold standard for diagnosis of adenoid hypertrophy is a fiberoptic nasal endoscopy, which provides a direct visual image of the nasopharynx with a dynamic assessment of any nasal airway blockage.^{7,8}

Adenoid hypertrophy is commonly managed with an adenoidectomy, which requires general anesthesia and is associated with complications involving perioperative respiratory distress and bleeding. While additional treatments and/or nonsurgical alternatives for the reduction of hypertrophic adenoid size are restricted, recent studies indicated that a topical nasal corticosteroid spray reduced adenoid size and improved symptoms of nasal airway blockage.^{9,10}

Several forms of corticosteroids are the first lines in the treatment of allergic diseases (e.g. urticaria, laryngitis, asthma, dermatitis). In addition, a topical nasal corticosteroid spray is effective in the treatment for allergic rhinitis, which is also associated with sleep disorders through nasal blockage, hypertrophy of the tonsils and adenoids and face deformities.¹¹

Oral corticosteroids have been used to treat upper airway blockages caused by adenotonsillar hypertrophy in infectious mononucleosis through their anti-inflammatory and lympholytic impacts.¹²

Similarly, some studies have reported that oral corticosteroids can be used for otitis media with effusion because of improved middle ear drainage by reducing edema or by decreasing the volume of the lymphoid tissue near the eustachian tube at the nasopharynx.¹³

However, there are rare results that present effects of oral corticosteroid in adenoid hypertrophy and related diseases. This study was aimed to evaluate the effect of short-term oral corticosteroid treatment on adenoid hypertrophy in patients receiving oral corticosteroids for any other reasons, using a fiberoptic nasal endoscopy and parental questionnaire (obstructive sleep apnea-18, OSA-18) on treatment outcome.

MATERIAL and METHODS

The study was conducted in our Departments of Otorhinolaryngology and Pediatrics between January 2013 and August 2013. This prospective observational study included 51 (34 males, 17 females) children between ages 2 and 11 who were decided to receive oral corticosteroid by the pediatrics clinic due to urticaria, laryngitis or asthma based on the following inclusion criteria: 1) history of habitual snoring for the last 3 months or longer and 2) adenoid hypertrophy diagnosed with an endoscopic examination by otolaryngologists. Children were excluded from the study if they met any of the following exclusion criteria: 1) presence of symptoms of acute respiratory infection; 2) use of nasal or systemic corticosteroid or antibiotics within 4 weeks prior to the study; 3) prior tonsil or adenoid surgery; and 4) a history of craniofacial, neuromuscular, or genetic disorders. 5) presence of grade 3 or grade 4 tonsillar hypertrophy.

Informed consent for participation in this study was obtained from the parent or legal guardian of each child inscribed. Initial evaluations of each patient upon entering the study included the following: history and physical examination, parental questionnaire (OSA-18), blood test, and adenoid size measurement. Allergic diseases were diagnosed in case patients complaining of typical symptoms showed positive diagnostic results.

We assessed blood tests (WBC, Hb, etc.) to detect the presence of any infection. Adenoid size measurements were evaluated transnasally with a "0" degree 2.7 rigid nasal endoscope (Storz, Tuttlingen, Germany) according to the classification described by percentage (%).¹⁴ Tonsil sizes were graded in physical examination.⁵ All patients received a 3-day course of a single oral corticosteroid treatment (1 mg/kg). After 1 month, all patients were reassessed to evaluate the adenoid size and parental questionnaire.

Sevinc BAYRAK, MD; Ekrem Said KANKILIC, MD; Ali Osman KÖKSAL, MD; Mehtap ACAR, MD; Avse TÜRKMEN, MD: Selen GÜLER. MD Role of Short-Term Oral Corticosteroid in Pediatric Sleep Disordered Breathing and Adenoid Hypertrophy on Treatment www.KBB-Forum.net Outcome

KBB-Forum 2018:17(3)

The first result was measured with the OSA-18 survey (Table 1), a trusted sensitive quality of life (OOL) measure for children with changing levels of sleep disordered breathing (SDB).¹⁵

The OSA-18 has been previously shown to contain acceptable test trustworthiness and internal expediency.¹⁵ The survey includes 18 items classified into 5 parts: sleep disturbance (4 items), physical suffering (4 items), emotional distress (3 items), daytime problems (3 items), and caregiver concerns (4 items). Items are marked on a 7-point ordinal scale (Table 1).

After the parental questionnaire, OSA-18, adenoid size of each patient were evaluated using the "0" degrees 2.7 rigid nasal endoscope transnasally by two otolaryngologists who were blinded to the status of the patients. Adenoid size causing airway obstruction was classified in four grades according to adenoid size occupying percentage (%) of the choanal area by the endoscopic images. According to the grading, grade 1 0-25%, grade 2 25-50%, grade 3 50-75%, grade 4 75-100%.¹⁴ All patients' tonsil sizes were evaluated in physical examination; grade 1, tonsils are located at tonsillar fossa and seen barely behind anterior pillar. grade 2, tonsils are seen easily behind anterior pillars. grade 3, tonsils are prolonged three-quarters of the way to the midline. grade 4, tonsils obstruct airway completely.5 Patients with grade 3 and 4 tonsillar hypertrophy were considered severe and excluded in the study because of causing sleep disordered breathing. The research project was approved by the Research Ethics Committee.

Continuous variables were tested for normal distribution by the Kolmogorov-Smirnov test. The variables are expressed as means \pm standard deviations. The Wilcoxon signed rank test was used for comparisons of parameters before and after treatment. The Spearman correlation coefficient was examined to evaluate the degree of association between the changes in OSA-18 scores and in adenoid size. A two-tailed p value <0.05 was considered significant, and the SPSS statistical package for Windows version 15.0 (SPSS Inc., Chicago, IL, USA) was used for the statistical analysis.

RESULTS

Table 2 summarizes the demographic data including the patient's age, gender and history of disease. All 51 children completed the 3-day course of a single oral corticosteroid (1mg/kg per day) treatment. There was no side effect of the corticosteroid usage during the follow up period in our study.

The changes in adenoid sizes and OSA-18 survey scores after treatment are shown in Table 3. Sleep disturbance and physical suffering were the highest rated fields, followed by caregiver concerns, daytime problems, and emotional distress. There was a significant reduction in the score of the sleep disturbance field (P<0.001) and physical symptom field (P<0.001) after treatment (Figure 1). The mean adenoid size occupying percentage of the choanal area was 57.4±14.4% before treatment and 39.8±15.8% after treatment. The mean adenoid grade was 2.73±0.64 before treatment and 2.25±0.60 after treatment. There was a statistically significant difference (P<0.001) between before and after treatment values in these results (Figure 2). There was a variable correlation between the changes in adenoid size and improvements in OSA-18 parameters (Table 4). There was statistically significant correlation between the change adenoid size and sleep disturbance, physical suffering, and emotional distress results. Although there were improvements in daytime function and caregiver concern results, correlation between the change in adenoid size was not statistically significant (Table 4).

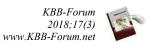

Table 1. Parental questionnaire (OSA-18) for sleep disordered breathing

Evaluation of sleep-disordered breathing	None						All the time
Sleep disturbance (S)	1	2	3	4	5	6	7
Loud snoring?	1	2	3	4	5	6	7
Breath holding spells or pause in breathing at night?	1	2	3	4	5	6	7
Chocking or gasping sounds while sleep?	1	2	3	4	5	6	7
Restless sleep or frequent awakening from sllep?	1	2	3	4	5	6	7
Physical suffering (P)	1	2	3	4	5	6	7
Mouth breathing because of nasal obstruction?	1	2	3	4	5	6	7
Frequent colds or upper respiratory obstruction?	1	2	3	4	5	6	7
Nasal discharge or runny nose?	1	2	3	4	5	6	7
Difficulty in swallowing foods?	1	2	3	4	5	6	7
Emotional distress (E)	1	2	3	4	5	6	7
Mood swings or temper tantrums?	1	2	3	4	5	6	7
Aggressive or hyperactive behaviour?	1	2	3	4	5	6	7
Discipline problems?	1	2	3	4	5	6	7
Daytime problems (D)	1	2	3	4	5	6	7
Excessive daytime drowsiness or sleepiness?	1	2	3	4	5	6	7
Poor attention span or concentration?	1	2	3	4	5	6	7
Difficulty getting out of bed in the morning?	1	2	3	4	5	6	7
Caregiver congress (C)	1	2	3	4	5	6	7
Caused you to worry about child's general health?	1	2	3	4	5	6	7
Created concern that child is not getting enough air?	1	2	3	4	5	6	7
Interfered with your ability to perform daily activities	1	2	3	4	5	6	7
Made you frustrated?	1	2	3	4	5	6	7

OSA-18: Obstructive sleep apnea-18.

Table 2. Characteristics of patients

Variables	Values		
Number of subjects	51		
Age (years)	6.15 ± 2.93		
Sex (F/M)	17 (33%)/34 (67%)		
Diagnosis			
Asthma	12 (24%)		
Laryngitis	30 (59%)		
Urticaria	9 (18%)		



Table 3. Adenoid size and Parental questionnaire (OSA-18) results before and after short-term oral corticosteroid treatment

	Before	After	p value
Adenoid size occupying percentage (%) of the choanal area	57.4 ± 14.4	39.8 ± 15.8	<0.001
Adenoid grade	2.73 ± 0.64	2.25 ± 0.60	< 0.001
Sleep disturbance	5.27 ± 1.27	2.98 ± 0.74	< 0.001
Physical suffering	5.47 ± 1.30	3.06 ± 0.71	< 0.001
Emotional distress	3.08 ± 0.82	2.37 ± 0.53	< 0.001
Daytime function	2.94 ± 0.76	2.33 ± 0.52	< 0.001
Caregiver concerns	5.10 ± 1.15	2.94 ± 0.71	< 0.001

OSA-18: Obstructive sleep apnea-18.

Table 4. Correlation between change in OSA-18 parameters and change in adenoid size (%)

	r value	p value
Sleep disturbance	0.456	0.001
Physical suffering	0.413	0.003
Emotional distress	0.415	0.002
Daytime function	0.329	0.018
Caregiver concerns	0.173	0.224

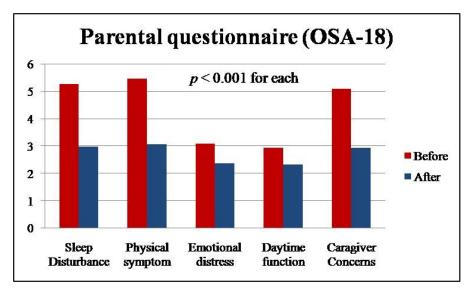

Fig 1: Comparison of symptom score between before and after 3 days course of oral corticosteroid treatment.

MD; Selen GÜLER, MD Role of Short-Term Oral Corticosteroid in Pediatric Sleep Disordered Breathing and Adenoid Hypertrophy on Treatment www. Outcome

Sevinc BAYRAK, MD; Ekrem Said KANKILIC, MD; Ali Osman KÖKSAL, MD; Mehtap ACAR, MD; Avse TÜRKMEN,

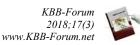

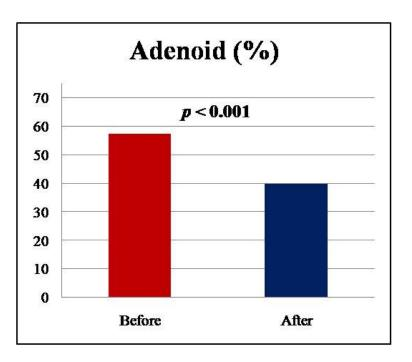

Fig 2: Comparison of adenoid size(%) between before and after 3 days course of oral corticosteroid treatment.

DISCUSSION

In this prospective study we observed significant improvement in both OSA-18 survey score and adenoid size in children who were decided to receive oral corticosteroid by the pediatrics clinic due to urticaria, laryngitis, or asthma with SDB and adenoid hypertrophy after a 3-day trial treatment. Among the OSA-18 survey's main items; sleep disturbance, physical suffering and emotional distress results were improved significantly while daytime problems and caregiver concerns results were also improved but not statistically significantly.

Any oral corticosteroid form was accepted among many steroid products. Systemic corticosteroid dose is 1 mg/kg per day to treat acute asthmatic attacks, urticaria, laryngitis, resolute middle ear effusions, and other allergic diseases; higher doses are occasionally used to reduce adenotonsillar hypertrophy during mononucleosis or to improve laryngeal inflammation.¹² All our patients had a complaint of diseases as acute asthmatic attacks, urticaria and laryngitis therefore they received 1 mg/kg oral corticosteroid per day.

There are many side effects of corticosteroids in children as slowing of growth, reduced ability to fight with infections, stomach ulcers, high blood pressure, increased appetite, weight gain, bone thinning etc. But almost all of these side effects occur in long-term treatments. In our study the treatment duration was 3 days. It is not expected to cause an extended depression of the hypothalamic-pituitary adrenal relation in short-term corticosteroid usage.¹⁶ In our study with short term follow up there was no side effect of corticosteroid usage.

There are many studies evaluating intranasal steroid effect on adenoid size. Mainly these studies showed reduction of adenoid size with intranasal steroid. Berlucchi et al.¹⁷ assessed the efficacy of an intranasal steroid (mometasone furonate) in the treatment of adenoid hypertrophy after a 40-day treatment and 77.7% of children had symptomatic healing. In other study, Brouilette et al.⁹ evaluated the effect of fluticasone propionate treatment for pediatric obstructive sleep apnea syndrome (OSAS). They used intranasal spray versus a placebo for 25 children with OSAS. In this study, 69% of patients showed improvements in symptom score. Cengel and Akyol in 2006 reported a study on the change in adenoid size after a 6-week course of an intranasal mometasone furoate treatment, where 67.2% of enrolled patients showed reductions in adenoid size after treatment.²³ Another study¹⁸ in 1995 reported a study of nasal beclomethasone for adenoid hypertrophy. After an 8-week treatment, the adenoid size mean reduction in adenoid/choana ratio was 29%.

Sevinç BAYRAK, MD; Ekrem Said KANKILIÇ, MD; Ali Osman KÖKSAL, MD; Mehtap ACAR, MD; Ayşe TÜRKMEN, MD; Selen GÜLER, MD Role of Short-Term Oral Corticosteroid in Pediatric Sleep Disordered Breathing and Adenoid Hypertrophy on Treatment Outcome www.KB.

KBB-Forum 2018;17(3) www.KBB-Forum.net

In our study, patients showed decreased results in mean adenoid size occupying percentage of the choanal area from $57.4\pm14.4\%$ to $39.8\pm15.8\%$ (p<0.001) and in mean adenoid grade from 2.73 ± 0.64 to 2.25 ± 0.60 (p<0.001) after a 3-day course of oral corticosteroid (1 mg/kg).

We have used the OSA-18 survey for evaluating the efficacy of short-term oral corticosteroid in symptomatic healing. The OSA-18 was used in several studies^{26,27} as a determiner of the efficacy of a treatment and it was reported as convenient and easily practicable.²⁸ In our study, there is a significant improvement in OSA-18 scores after oral corticosteroid.

Several methods (x-ray graphs, nasal endoscopy, and digital palpation) have been used to evaluate adenoid tissue. However, there is not much agreement on the best way to evaluate the size and location of adenoid tissue in the preoperative period. X-ray graphs have some side effects, such as imperfect images19 of anatomic structures and radiation.^{11,15} Unstable soft anatomic tissues may be affected with positional changes and breathing, so views of x-ray graphs may be incorrect.²⁰ Nasal endoscopy is a safe, reliable, and simply tolerated diagnostic method if suitable endoscopes are used under proper conditions. It provides impartial and optimal results.²¹ For this reason, we used nasal endoscopy to assess adenoid tissue size. Based on the nasal endoscopy we used two classification methods: adenoid size occupying percentage (%) of the choanal area¹⁴ and grading method.²²

The mechanism of the reduction in adenoid tissue size is unclear. Adenoid tissue had ample glucocorticoid receptors. Glucocorticoid receptor mRNA expression was increased in OSA-derived adenoid and tonsil tissues in recurrent throat infections.²⁴ Therefore, these children may reply properly to treatment with steroids. Mechanisms for the efficacy of steroids on the decrease in nasal airway obstruction include lympholytic effects through the glucocorticoid receptors that cause a direct reduction in adenoid size; a decrease in adenoid inflammation through the anti-inflammatory effect of steroids.²⁵ In our study, oral corticosteroid influenced the degree of change in adenoid size and OSA-18 score. We supposed that improvements of symptomatic problems in patients are due not only to the decreased adenoid size but also to the increased nasal passage clearance.

There are some limitations to this study. We could not have a control group. All our patients should have to use oral corticosteroid because of their

diseases like laryngitis, asthma, urticaria. So our study design was not suitable for control group with placebo. The other limitation is the lack of long-term follow-up. If we had conducted long-term follow-up, we could have had a clearer decision about the efficacy and long term side effects of oral corticosteroid. We consider that without knowing the long term results of oral corticosteroid, it shouldn't be used as a routine treatment for adenoid hypertrophy and SDB. The other limitation is the lack of polysomnography (PSG). PSG is more valuable to evaluate the severity of SDB.^{29,30} PSG is a costly diagnostic method and has a difficulty to apply to pediatric patients. For this reason we used OSA- 18 survey to evaluate the severity of SDB.

CONCLUSION

We observed reduction in adenoid size and symptomatic healing of SDB with 3-day course of oral corticosteroid. Without knowing the long term efficiency and systemic effect results of 3-day oral corticosteroid, it shouldn't be used as a routine treatment for adenoid hypertrophy and SDB.

REFERENCES

- Brodsky L, Koch RJ. Bacteriology and immunology of normal and diseased adenoids in children. Arch Otolaryngol Head Neck Surg. 1993; 119:821-9.
- Javadyan A, Papadopoulos NG, Kafetzis DA. Rhinovirus infections and adenoidal hypertrophy: do they interact with atopy in children?. Expert Rev Anti Infect Ther. 2003;1: 223-9.
- 3. Rutkow IM. Ear, nose, and throat operations in the United States, 1979 to 1984. Arch Otolaryngol Head Neck Surg. 1986;112:873-6.
- Kenna MA. Tonsils and adenoids. In: Behrman RE, Liegman RM, Jenson HB, eds. Nelson Textbook of Pediatrics. Philadelphia, PA: W.B. Saunders; 2000:1267-8.
- Guilleminault C, Korobkin R, Winkle R. A review of 50 children with obstructive sleep apnea syndrome. Lung. 1981;159:275-87.
- Wormald PJ, Prescott CA. Adenoids: Comparison of radiological assessment methods with clinical and endoscopic findings. J Laryngol Otol. 1992;106:342-4.
- Wang D, Clement P, Kaufman L, Derde MP. Fiber-optic examination of the nasal cavity and nasopharynx in children. Int J Pediatr Otorhinolaryngol. 1992;24:35-44.
- Chisholm EJ, Lew-Gor S, Hajioff D, Caulfield H. Adenoid size assessment: a comparison of palpation, nasendoscopy, and mirror examination. Clin Otolaryngol. 2005;30:39-41.
- Brouillette RT, Manoukian JJ, Ducharme FM, Oudjhane K, Earle LG, Ladan S, et al. Efficacy of fluticasone nasal spray for pediatric obstructive sleep apnea. J Pediatr. 2001;138:838-44.
- Alexopoulos EI, Kaditis AG, Kalampouka E, Kostadima E, Angelopoulos NV, Mikraki V, et al. Nasal corticosteroids for children with snoring. Pediatr Pulmonol. 2004; 38:161-7.

Sevinç BAYRAK, MD; Ekrem Said KANKILIÇ, MD; Ali Osman KÖKSAL, MD; Mehtap ACAR, MD; Ayşe TÜRKMEN, MD; Selen GÜLER, MD Role of Short-Term Oral Corticosteroid in Pediatric Sleep Disordered Breathing and Adenoid Hypertrophy on Treatment Outcome

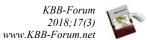

- Bousquet J, Khaltaev N, Cruz AA, Denburg J, Fokkens WJ, Togias A, et al. Allergic Rhinitis and its Impact on Asthma (ARIA) 2008 update (in collaboration with the World Health Organization, GA(2) LEN and AllerGen). Allergy. 2008; 63:8-160.
- 12. Relkin R. The use of steroids in infectious mononucleosis. N Y State J Med. 1960; 60:3876-9.
- Macknin ML, Jones PK. Oral dexamethasone for treatment of persistent middle ear effusion. Pediatrics. 1985; 75:329-35.
- P. Cassano, M. Gelardi, M. Cassano, M.L. Fiorella, R. Fiorella. Adenoid tissue rhinopharyngeal obstruction grading based on fiber endoscopic findings: a novel approach to therapeutic management. Int J Pediatr Otorhinolaryngol. 2003; 67:1303-9.
- Silva VC, Leite AJ. Quality of life in children with sleepdisordered breathing: evaluation by OSA-18. Braz J Otorhinolaryngol. 2006;72:747-56.
- Haynes R, Murad F. The adrenocorticosteroid hormones:adrenocortical steroid and their synthetic analog. In: Goodman LS, Gilman A, eds. The Pharmacological Basis of Therapeutics. New York: Macmillan; 1985:603-20.
- 17. Berlucchi M, Salsi D, Valetti L, Parrinello G, Nicolai P. The role of mometasone furoate aqueous nasal spray in the treatment of adenoidal hypertrophy in the pediatric age group: preliminary results of a prospective, randomized study. Pediatrics. 2007;119:1392-7.
- 18. Demain JG, Goetz DW. Pediatric adenoidal hypertrophy and nasal airway obstruction: reduction with aqueous nasal beclomethasone. Pediatrics. 1995;95:355-64.
- 19. Vogler RC, li FJ, Pilgram TK. Age-specific size of the normal adenoid pad on magnetic resonance imaging. Clin Otolaryngol Allied Sci. 2000;25:392-5.
- 20. Britton PD. Effect of respiration on nasopharyngeal radiographs when assessing adenoidal enlargement. J Laryngol Otol. 1989;103:71-3.
- 21. Kindermann CA, Roithmann R, Lubianca Neto JF. Sensitivity and specificity of nasal flexible fiberoptic endoscopy in the diagnosis of adenoid hypertrophy in children. Int J Pediatr Otorhinolaryngol. 2008;72:63-7.
- 22. Parikh SR, Coronel M, Lee JJ, Brown SM. Validation of a new grading system for endoscopic examination of adenoid hypertrophy. Otolaryngol Head Neck Surg. 2006;135:684-7.
- 23. Cengel S, Akyol MU. The role of topical nasal steroids in the treatment of children with otitis media with effusion and/or adenoid hypertrophy. Int J Pediatr Otorhinolaryngol. 2006;70:639-45.
- Goldbart AD, Veling MC, Goldman JL, Li RC, Brittian KR, Gozal D. Glucocorticoid receptor subunit expression in adenotonsillar tissue of children with obstructive sleep apnea. Pediatr Res. 2005;57:232-6.
- Chadha NK, Zhang L, Mendoza-Sassi RA, César JA. Using nasal steroids to treat nasal obstruction caused by adenoid hypertrophy: does it work?. Otolaryngol Head Neck Surg. 2009;140:139-47.
- 26. Franco RA Jr, Rosenfeld RM, Rao M. First place--resident clinical science award 1999: quality of life for children with

obstructive sleep apnea. Otolaryngol Head Neck Surg. 2000; 123:9-16.

- Mitchell RB, Kelly J. Quality of life after adenotonsillectomy for SDB in children. Otolaryngol Head Neck Surg. 2005;133:569-72.
- Sohn H, Rosenfeld RM. Evaluation of sleep-disordered breathing in children. Otolaryngol Head Neck Surg. 2003;128:344-52.
- O. Yoruk, H. Alp, S. Yuksel, E. Bakan. DNA damage in children with obstructive adenotonsillar hypertrophy. J Craniofac Surg. 2014;25:2156-9.
- N.A. Goldstein, J.C. Post, R.M. Rosenfeld, T.F. Campbell. Impact of tonsillectomy and adenoidectomy on child behavior. Arch. Otolaryngol. Head Neck Surg. 2000;126:494-8.